

STRANGE FOREIGN BODIES REMOVED BY US FROM UGI TRACT



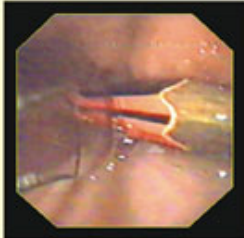

PENCIL



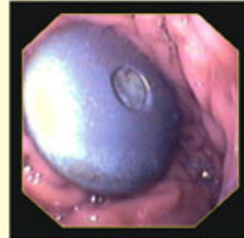

BATTERY



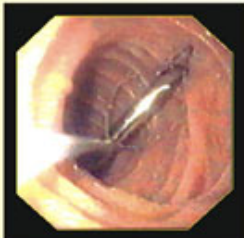

SCREW DRIVER



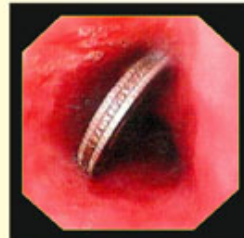

COIN IN ESOPHAGUS



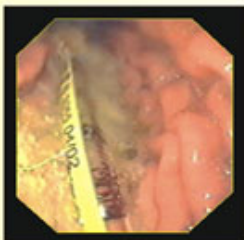

THERMOMETER



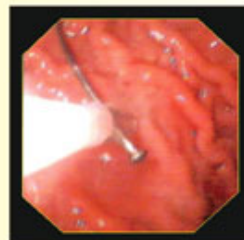

NAIL IN STOMACH



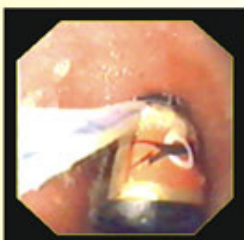

CELL



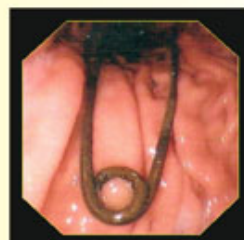

SAFETY PIN IN STOMACH

H
O
P
E

Hope Gastrointestinal Diagnostic Clinic

A unit of Hope Clinic & Maternity Centre Pvt. Ltd., # 1184, Sector 21-B, Chandigarh

INTERESTING FOREIGN BODIES REMOVED BY US OVER THE YEARS ENDOSCOPICALLY



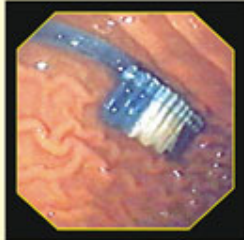

TOOTH BRUSH



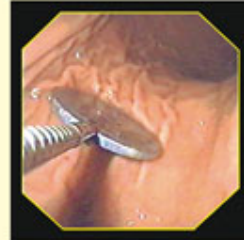

COINS



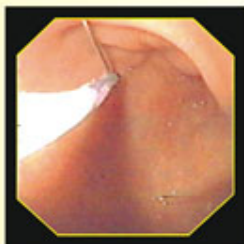

NEEDLE



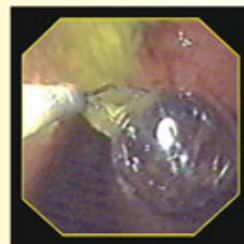

BULB



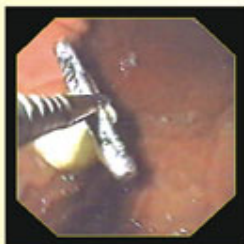

NAIL



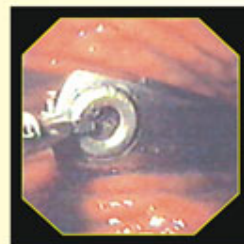

NAIL CUTTER



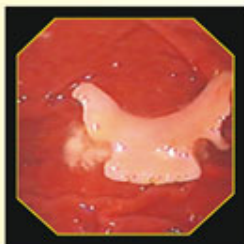

DENTURE



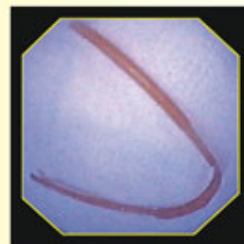

TONGUE CLEANER

H
O
P
E

All Photographs are property of Hope Clinics

Hope Gastrointestinal Diagnostic Clinic

A unit of Hope Clinic & Maternity Centre Pvt. Ltd., # 1184, Sector 21-B, Chandigarh

© 2013 Hope Gastrointestinal Diagnostic Clinic. All rights reserved. This document is the property of Hope Gastrointestinal Diagnostic Clinic. No part of this document may be reproduced, stored in a retrieval system, or transmitted, in any form or by any means, without the prior written permission of Hope Gastrointestinal Diagnostic Clinic.